Elektrokardiografia

Július Cirák

Krvný obeh v srdcovo – cievnom systéme

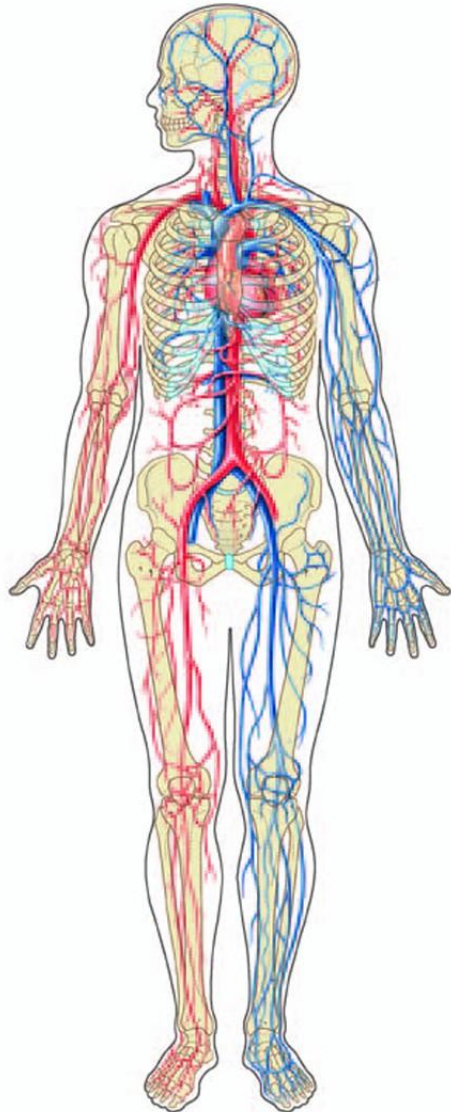

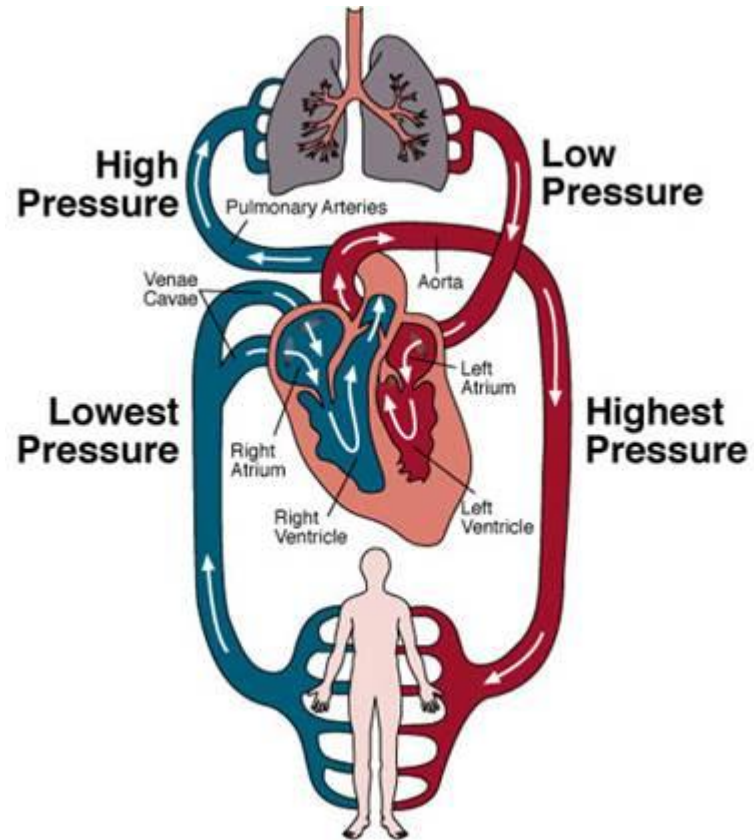

Srdcový cyklus – systola, diastola

Cardiac Cycle



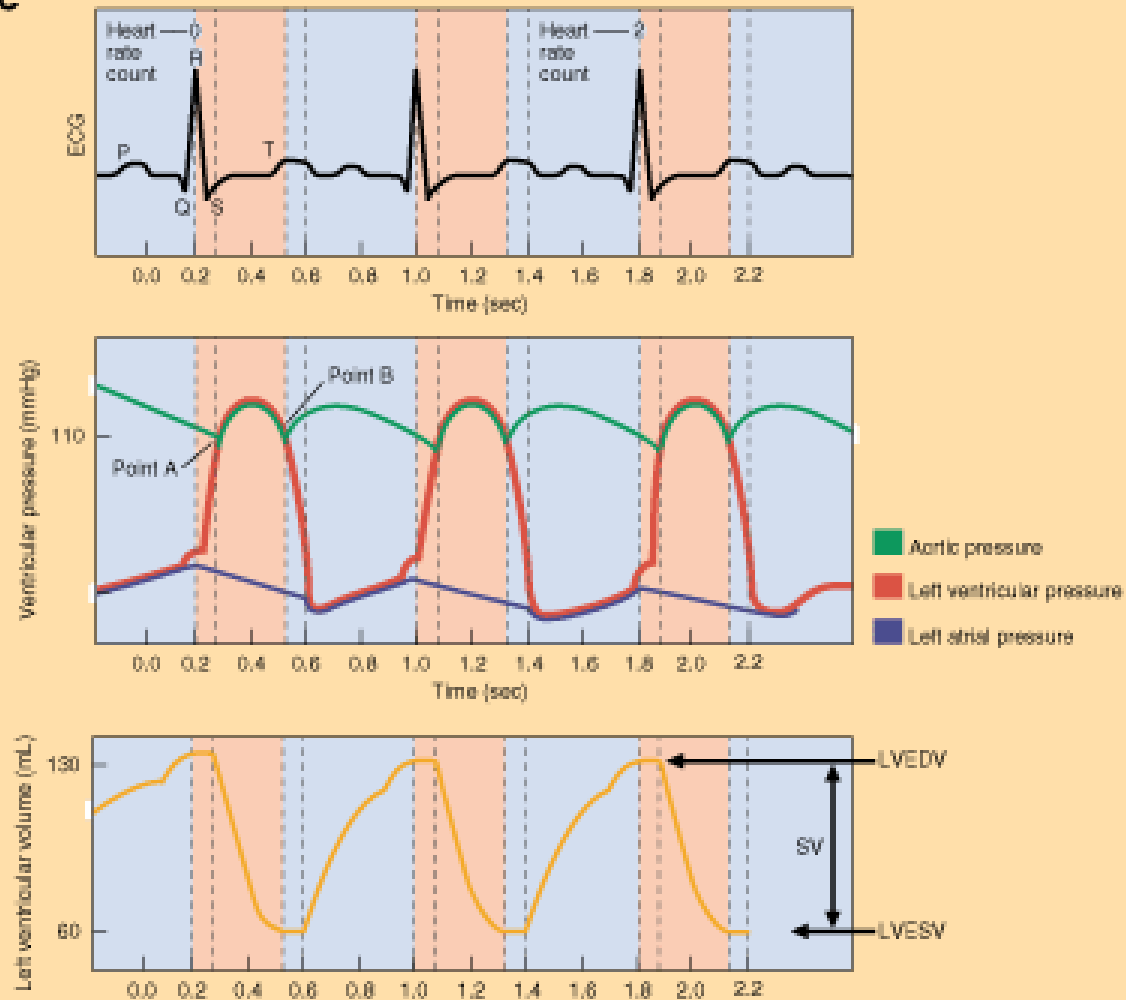

Priebeh excitácie po srdcových stenách



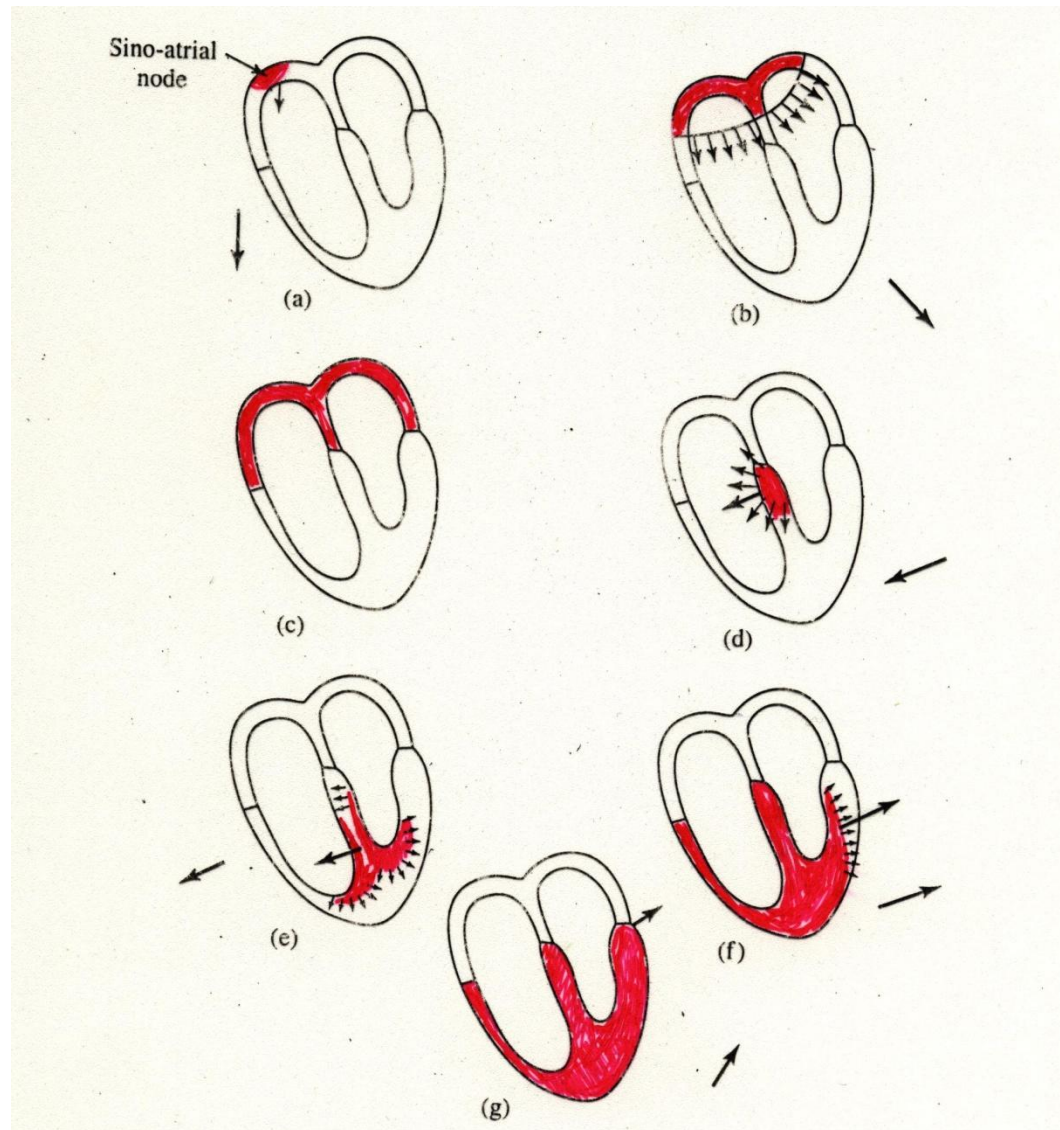

Willem Einthoven



Bipolárne končatinové zvody

Electrocardiographic Leads and Their Axes

Limb leads



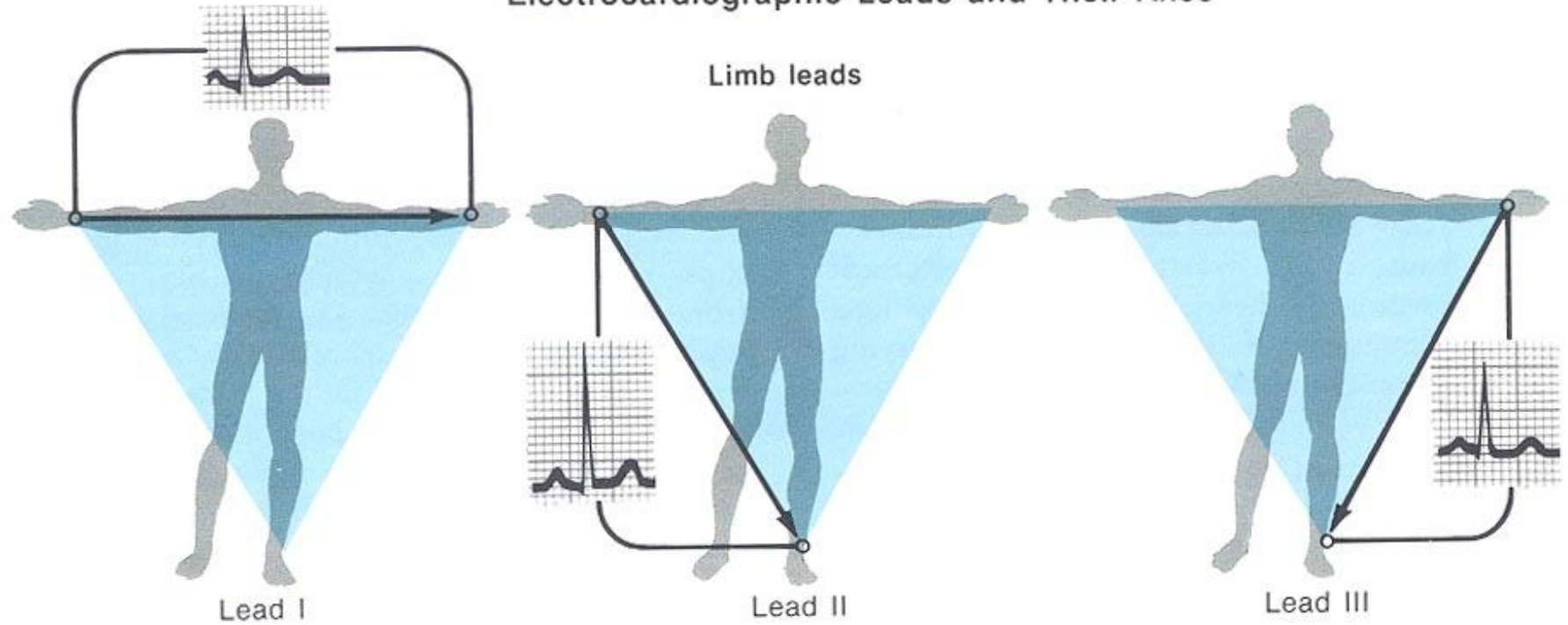

Vodivé tkanivo v srdci



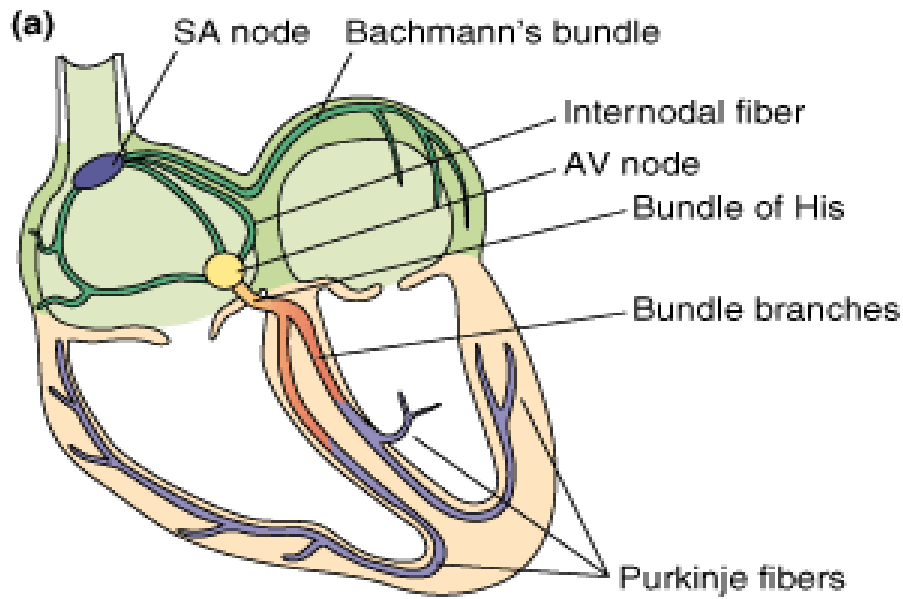

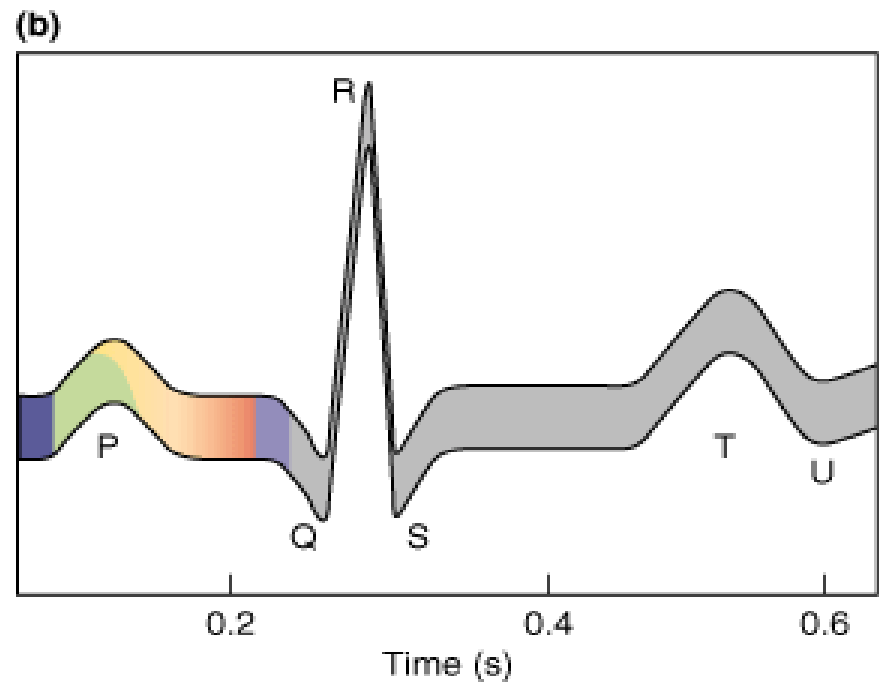

Interpretácia EKG

